

CASE REPORT

[Previous Article](#) [ToC](#) [Next Article](#)

Search

SEARCH

Year : 2007 | Volume : 41 | Issue : 3 | Page : 244-245

Fibular hydatid cyst

Hamidreza Arti¹, Hossein Yousofi Darani²

¹ Department of Orthopedic Surgery, Kashani Hospital, Faculty of Medicine, Shahrekord University of Medical sciences, Shahrekord, Iran

² Department of Parasitology, Kashani Hospital, Faculty of Medicine, Shahrekord University of Medical sciences, Shahrekord, Iran

Click [here](#) for **correspondence address** and email

Download Article (pdf)
 Email Article
 Print Article
 Read / Write a Comment
 Citation Manager

Abstract

Hydatid disease is caused by the tapeworm *Echinococcus*. Genus *Echinococcus* has different species including *Echinococcus vogeli*, *Echinococcus granulosus* and *Echinococcus multilocularis*. *Echinococcus granulosus* is the most common cause of hydatid disease in humans. This disease occurs either through direct ingestion of parasite eggs from contact with infected dogs or indirectly from the ingestion of contaminated water or food.

Infestation of hydatid disease in humans most commonly occurs in the liver (55-70%), followed by the lungs (18-35%). Bone hydatidosis however is very rare (3%). We present herein a case of hydatid cyst of the fibula, which is an uncommon site for the occurrence of this disease.

Keywords: Bone cyst, hydatid disease, pathologic fracture

How to cite this article:

Arti H, Darani HY. Fibular hydatid cyst. Indian J Orthop 2007;41:244-5

How to cite this URL:

Arti H, Darani HY. Fibular hydatid cyst. Indian J Orthop [serial online] 2007 [cited 2008 Nov 25];41:244-5. Available from: <http://www.ijonline.com/text.asp?2007/41/3/244/33692>

Hydatid disease is endemic in the Middle East, including Iran. [1] Though skeletal involvement is usually secondary to hepatic or pulmonary hydatidosis, it may, on occasion, occur as the primary disease. [2] Cases have been reported in the vertebrae, the femur, the tibia and the pelvis but have not been reported in fibular bone. [3],[4],[5] Intraosseous lesions usually begin at the epiphysis and may be polycystic or may occur, though less often, in the form of a solitary hydatid cyst. [6] The polycystic type occurs because the cyst is unable to expand and fragments causing diffuse spreading of the daughter

Similar in PUBMED

Search Pubmed for

- Arti H
- Darani HY

Email Alert *

Add to My List *

* Registration required (free)

Abstract

Case Report

Discussion

References

Article Figures

Article Access Statistics

Viewed	1940
Printed	15
Emailed	0
PDF Downloaded	94
Comments	[Add]

Figures and Tables





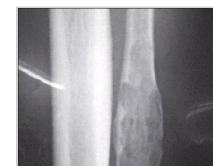

cyst and scolices along the bone canals owing to bone rigidity. In both types of hydatid cyst, pressure absorption of the bone, with resultant thinning and fracturing and extension through the periosteum and soft tissues are known to occur. [7] Hydatid disease of the bone is often asymptomatic for a long duration and is usually detected after a sudden fracture, secondary infection or neurovascular lesion caused by compression. [3],[4],[6],[7],[8] A definite preoperative diagnosis without histological examination is often difficult, as there are not pathognomonic signs. Radiographic findings, perhaps misdiagnosed as those of other lesions and immunologic test, are of limited value. [9] We herein present a case of hydatid cyst of fibula, which is an uncommon site for occurrence of this disease.

Case Report ▲

A 42-year-old shepherd presented with a two-week history of sudden pain and very mild swelling in the left lower leg. A tender swelling was noted at the upper to middle third of the left lateral aspect of leg. Radiographic findings revealed a multiple osteolytic lesion of the fibula with no reactive sclerosis [Figure - 1]. A clinical diagnosis of a benign bone cyst was considered and an excisional biopsy was performed.

A direct lateral approach to the fibula after protection of the proneal nerve was used and surgical exposure was easily achieved. The osteotomy and resection of the bone cyst was done about 10 cm above and below its borders. After the resection of the bone cyst, the wall was opened by a curette and translucent cyst was seen.

Histopathology revealed the characteristic trilamellar hydatid cyst wall and scolices of *Echinococcus granulosus* scattered amidst fragments of bone and bone marrow [Figure - 2] were seen.

An ultrasound of the abdomen was later performed and did not reveal hydatid cyst in the lung or the liver. The patient was treated with albendazole for three cycles at a dose of 400mg twice a day for four weeks followed by a two- week rest without therapy. [10],[11] The patient was followed for one year with no recurrence of the lesion.

Discussion ▲

The disease in the bone and joint begins once the blood-borne scolex settles there. It is a very slow process and therefore, bone cysts are seldom discovered in childhood, even though infestation probably occurs at this time. [12] There is fragmentation and conglomeration of the daughter cyst. The bone offers mechanical resistance. Due to pressure, the trabeculae are absorbed and if the cortex is breached, the cyst expands uniformly in the soft tissues. Articular cartilage and intervertebral disc offer the least resistance to growth. [13],[14]

Disease should be suspected in cystic lesions affecting the bone, especially in endemic areas, as it may easily be misdiagnosed. It can mimic tuberculosis, simple bone cyst, sub-acute arthritis, giant cell tumors, malignant fibrous histiocytoma, myeloma and chondrosarcoma. [15] Diagnosis of bone hydatidosis is based on roentgenographic findings and sometimes is established after surgery. Because of the poor results with medical treatment, osseous hydatidosis must be treated by a radical operation with wide excision. [16]

The purpose of this article is to alert orthopedic surgeons of this rare condition to emphasize the fact that this disease should be suspected in cystic lesions affecting any organ in the body, especially in

endemic areas of the world and open and percutaneous needle biopsies should be avoided in such cases.

References

1. Yousofi Darani H, Avijgan M, Karimi K, Manouchehri K, Massoud S. Seroepidemiology of hydatid cyst in Charmahal and Bakhtiary province of Iran. *Iran J Public Health* 2003;32:31-3. [↑](#)
2. Patond KR, Srivastava SK, Kumar N. Musculoskeletal hydatidosis. *Indian Pract* 1991;54:299-302. [↑](#)
3. Karray S, Zlitni M, Fowels JV, Zouari O, Slimane N, Kassab MT, *et al* . Vertebral hydatidosis and paraplegia. *J Bone Joint Surg Br* 1990;72:84-8. [↑](#)
4. Knudsen C, Marks R, Learmonth GM. Orthopaedic hydatid disease. *J Bone Joint Surg* 1988;70:504. [↑](#)
5. Voutsinas S, Sayakos J, smyrnis P. Echinococcus infestation complicating total hip replacement. *J Bone Joint Surg Am* 1987;69:1456-8. [↑](#) [\[PUBMED\]](#)
6. Pintilie DC, Panoza G, Hatmanu D, Fahrer M. Echinococcosis of the humerus. Treatment by resection and bone-grafting: A case report. *J Bone Joint Surg Am* 1966;48:957-61. [↑](#)
7. Morris DL. Musculoskeletal hydatid disease. Coombs R, Fitzgerald RH Jr, editors. *Infections in the orthopaedic patients*. Butter Worth and Co Ltd.: London; 1989. p. 314-22. [↑](#)
8. Ferrandez HD, Gomez-Castresana F, Lopez-Duran L, Mata P, Brandau D, Sanchez-Barba A. Osseous hydatidosis. *J Bone Joint Surg Am* 1978;60:685-90. [↑](#) [\[PUBMED\]](#)
9. Barrett NR, Thomas D. Pulmonary hydatid disease. *Br J Surg* 1952;40:222-44. [↑](#) [\[PUBMED\]](#)
10. El-On J. Benzimidazole treatment of cystic echinococcosis. *Acta Trop* 2003;85:243-52. [↑](#) [\[PUBMED\]](#) [\[FULLTEXT\]](#)
11. King Charles H, Cestodes Mandell GL, Bennett JE, Dolin R, Mandell, Douglas. *Bennett's Principles and practice of infectious disease*. Churchill-Livingstone: Philadelphia; 2005. p. 3291. [↑](#)
12. Kumar R, Cornah MS, Morris DL. Hydatid cyst: A rare cause of a pathological fracture: A case report. *Injury* 1984;15:284-5. [↑](#) [\[PUBMED\]](#)
13. Alldred AJ, Nisbet NW. Hydatid disease of bone in Australia. *J Bone Joint Surg Br* 1964;46:260-7. [↑](#) [\[PUBMED\]](#) [\[FULLTEXT\]](#)
14. Saidi F. *Surgery of Hydatid disease: Hydatid cyst of bone*. WB Saunders: London; 1976. p. 338-51. [↑](#)
15. Booz MK. Hydatid disease of bone in Kuwait with special reference to differential diagnosis. *J Kuwait Med Assoc* 1968;2:27. [↑](#)
16. Zlitni M, Ezzaouia K, Lebib H, Karray M, Kooli M, Mestiri M. Hydatid cyst of bone: diagnosis and treatment. *World J Surg*. 2001;25:75-82. [↑](#)

Correspondence Address:

Hamidreza Arti
Iran-Isfahan-Khyaban, Shykh Sadogh, Shomali Khyaban Pepsicola No: 88, Postal Code 8163984811
Iran

 [Login to access the email ID](#)

Source of Support: None, **Conflict of Interest:** None

Figures

[\[Figure - 1\]](#), [\[Figure - 2\]](#)



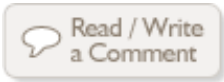

[◀ Previous Article](#)

[Next Article ▶](#)

[Contact us](#) | [Sitemap](#) | [Advertise](#) | [What's New](#) | [Feedback](#) | [Copyright and Disclaimer](#)

© 2006 - Indian Journal of Orthopaedics | A journal by Medknow

Online since 9th November, 2006