

Author: [ADVANCED](#) Volume Page
Keyword:



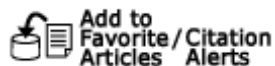

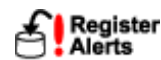

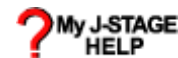

[TOP](#) > [Available Issues](#) > [Table of Contents](#) > [Abstract](#)

PRINT ISSN : 0040-8891

The Bulletin of Tokyo Dental College

Vol. 50 (2009) , No. 2 :91-96

[\[PDF \(214K\)\]](#) [\[References\]](#)

Reestablishment of Occlusion with Prosthesis and Composite Resin Restorations

[Alcio Rosalino Garcia^{1\)}](#), [Renato Herman Sundfeld^{2\)}](#) and [Rodrigo Sversut de Alexandre^{2\)}](#)

1) *Department of Dental Materials and Prosthodontics, Araatuba Dental School-UNESP*

2) *Department of Restorative Dentistry, Araatuba Dental School-UNESP*

(Received February 22, 2008)

(Accepted December 10, 2008)

Abstract: Here, we present a case report on prosthetic reconstruction of posterior teeth and composite resin restoration of anterior teeth yielding considerable esthetic improvement, reestablishment of disocclusion guides and function.

Key words: [Occlusion](#), [Composite resin](#), [Prosthesis](#)

[\[PDF \(214K\)\]](#) [\[References\]](#)

Download Meta of Article[\[Help\]](#)

[RIS](#)

[BibTeX](#)

To cite this article:

Alcio Rosalino Garcia, Renato Herman Sundfeld and Rodrigo Sversut de Alexandre:
"Reestablishment of Occlusion with Prosthesis and Composite Resin Restorations". The
Bulletin of Tokyo Dental College, Vol. **50**: 91-96 (2009) .

doi:10.2209/tdcpublication.50.91

JOI JST.JSTAGE/tdcpublication/50.91



[Japan Science and Technology Information Aggregator, Electronic](#)

