

**PEDIATRIC DENTAL JOURNAL** International Journal of  
Japanese Society of Pediatric Dentistry  
The Japanese Society of Pediatric Dentistry

Available Issues | Japanese >> Publisher Site

Author:  Keyword:  Search **ADVANCED**



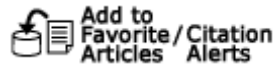

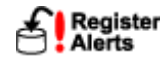

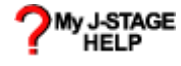

[TOP](#) > [Available Issues](#) > [Table of Contents](#) > [Abstract](#)

ONLINE ISSN : 1880-3997

PRINT ISSN : 0917-2394

## Pediatric Dental Journal

Vol. 15 (2005) , No. 1 pp.139-142

[\[PDF \(154K\)\]](#) [\[References\]](#)

### Unusual case of internal resorption in cervical region of maxillary left lateral incisor

Kazuhiko Nakano<sup>1)</sup>, Noriko Shimizu<sup>1)</sup>, Takashi Komura<sup>2)</sup> and Takashi Ooshima<sup>1)</sup>

1) Department of Pediatric Dentistry, Osaka University Graduate School of Dentistry

2) Komura Pedodontics and Orthodontics

(Received on July 20, 2004)

(Accepted on October 15, 2004)

**Abstract** We treated an unusual case of internal resorption of the maxillary left lateral incisor seen in a 15-year-old female. The patient was referred to our clinic complaining of repeated cold pain and spontaneous pain in the maxillary left lateral incisor region. An intraoral examination revealed that the tooth was a microdont with a large tubercle, with a pink spot observed in the mesio-palatal area, while radiograph revealed an unusual radiolucent lesion in the cervical area of the affected tooth. Our diagnosis was internal resorption and the affected tooth symptoms ceased after a pulpectomy was performed. Over the next 3 years, periodical examinations performed at 3-month intervals did not reveal further resorption.

**Key words** Internal resorption, Maxillary lateral incisor, Pulpectomy

[\[PDF \(154K\)\]](#) [\[References\]](#)

Download Meta of Article [\[Help\]](#)

[RIS](#)

[BibTeX](#)

To cite this article:

Kazuhiko Nakano, Noriko Shimizu, Takashi Komura and Takashi Ooshima: Unusual case of internal resorption in cervical region of maxillary left lateral incisor . *Ped Dent J* **15**: 139-142, 2005 .



---

[Japan Science and Technology Information Aggregator, Electronic](#)

