

PEDIATRIC DENTAL JOURNAL International Journal of
Japanese Society of Pediatric Dentistry
The Japanese Society of Pediatric Dentistry

Available Issues | Japanese >> Publisher Site

Author: Keyword: Search **ADVANCED**



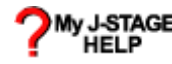

[TOP](#) > [Available Issues](#) > [Table of Contents](#) > [Abstract](#)

ONLINE ISSN : 1880-3997

PRINT ISSN : 0917-2394

Pediatric Dental Journal

Vol. 18 (2008) , No. 2 pp.192-195

[\[PDF \(498K\)\]](#) [\[References\]](#)

Dens evaginatus associated with dens invaginatus: A rare case with affected maxillary lateral incisors

Patrícia Nivoloni Tannure¹⁾, Erika Calvano Kuchler¹⁾, Rafael de Lima Pedro¹⁾, Marcelo de Castro Costa¹⁾ and Alexandre Rezende Vieira²⁾

1) Department of Pediatric Dentistry and Orthodontics, School of Dentistry, Federal University of Rio de Janeiro

2) Departments of Oral Biology and Pediatric Dentistry, and Center for Craniofacial and Dental Genetics, School of Dental Medicine, and Department of Human Genetics, Graduate School of Public Health, University of Pittsburgh

(Received on January 29, 2008)

(Accepted on June 17, 2008)

Abstract Dens invaginatus and dens evaginatus are dental developmental variations of shape that usually occur in isolation but can be observed in association with other dental anomalies. However, no publications have reported the same patient with maxillary lateral incisors affected one by dens evaginatus (right side) and the other by dens invaginatus (left side). This article presents a case of an 8-year-old boy with the presence of abnormal crown morphology in unerupted permanent maxillary lateral incisors. The right maxillary incisor revealed dens evaginatus and the left maxillary incisor presented dens invaginatus. The treatment plan consisted of following up the eruption of maxillary lateral incisors and prophylactic restorative procedure.

Key words Dens in dente, Odontogenesis, Tooth abnormalities

[\[PDF \(498K\)\]](#) [\[References\]](#)

Download Meta of Article [\[Help\]](#)

[RIS](#)

[BibTeX](#)

To cite this article:

Patrícia Nivoloni Tannure, Erika Calvano Kuchler, Rafael de Lima Pedro, Marcelo de Castro Costa and Alexandre Rezende Vieira: Dens evaginatus associated with dens invaginatus: A rare case with affected maxillary lateral incisors . *Ped Dent J* **18**: 192-195, 2008 .

JOI JST.JSTAGE/pdj/18.192

Copyright (c) 2008 by The Japanese Society of Pediatric Dentistry



[Japan Science and Technology Information Aggregator, Electronic](#)

