

**PEDIATRIC DENTAL JOURNAL** International Journal of  
Japanese Society of Pediatric Dentistry  
The Japanese Society of Pediatric Dentistry

Available Issues | Japanese >> Publisher Site

Author:  Keyword:  Search **ADVANCED**



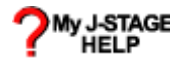

[TOP](#) > [Available Issues](#) > [Table of Contents](#) > [Abstract](#)

ONLINE ISSN : 1880-3997

PRINT ISSN : 0917-2394

## Pediatric Dental Journal

Vol. 18 (2008) , No. 1 pp.64-69

[\[PDF \(471K\)\]](#) [\[References\]](#)

### Four fused incisors in the maxillary and mandibular primary dentitions

Kiyoshi Mochizuki<sup>1)</sup>, Mika Mochizuki<sup>1)</sup>, Mizuho Kobayashi<sup>1)</sup>, Keiichiro Tsujino<sup>1)</sup>, Yumi Ohtawa<sup>1)</sup> and Masashi Yakushiji<sup>1)</sup>

1) Department of Pediatric Dentistry, Tokyo Dental College

(Received on September 7, 2007)

(Accepted on February 5, 2008)

**Abstract** Bilateral dental fusion in the primary dentition is a dental anomaly. However, bilateral fusion of maxillary and mandibular primary central and lateral incisors is very rare. The fused teeth were considered to consist of the bilateral upper and lower primary central incisor and lateral incisor. The maxillary primary central and lateral incisors were joined both on the right and left sides of the arch. Bilateral occurrence of unusually large teeth in the lower incisor region was observed. Radiographically, the maxillary fused teeth were observed to have separate coronary parts. The pulp chambers were separate in case of the upper left fused teeth. The other 3 fused teeth were observed to have a single pulp chamber and root canal. The 4 fused teeth in this case did not include any supernumerary teeth.

**Key words** Fused tooth, Maxillary and mandibular dentition, Primary central incisor, Primary lateral incisor

[\[PDF \(471K\)\]](#) [\[References\]](#)

Download Meta of Article [\[Help\]](#)

[RIS](#)

[BibTeX](#)

To cite this article:

Kiyoshi Mochizuki, Mika Mochizuki, Mizuho Kobayashi, Keiichiro Tsujino, Yumi Ohtawa and Masashi Yakushiji: Four fused incisors in the maxillary and mandibular primary dentitions . *Ped Dent J* **18**: 64-69, 2008 .



---

[Japan Science and Technology Information Aggregator, Electronic](#)

