

Turkish Journal of Medical Sciences

Turkish Journal

of

Medical Sciences

Association of Invasive Breast Carcinoma and Glioblastoma Multiforme: a Case Report with Histological and Immunohistochemical Features

M. Şerefettin CANDAN¹, Merih GÜRAY¹, R. Serhat ERBAYRAKTAR², Feridun ACAR², Tülay CANDAN

¹Department of Pathology, Faculty of Medicine, Dokuz Eylül University, İnciraltı, İzmir - TURKEY

²Department of Neurosurgery, Faculty of Medicine Dokuz Eylül University, İnciraltı, İzmir - TURKEY



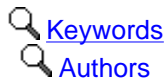

[Keywords](#)

[Authors](#)

Key Words: Breast carcinoma, glioblastoma multiforme, immunohistochemistry, associated neoplasms



medsci@tubitak.gov.tr

[Scientific Journals Home Page](#)

Turk J Med Sci 2004; **34**(2): 131-135.

Full text: [pdf](#)

Other articles published in the same issue: [Turk J Med Sci,vol.34,iss.2.](#)