Case Report

# Left-Sided Angiosarcoma of Heart: A Rare Case

Maryam Moshkani Farahani, MD\*, Davood Kazemi Saleh, MD, Yahya Dadjoo, MD, Bahram Pishgoo, MD

Baqiatollah Medical and Research Center, Baqiatallah University of Medical Sciences, Tehran, Iran.

Received 24 June 2008; Accepted 14 August 2008

#### Abstract

A 22-year-old man presented with exertional dyspnea commencing one month prior to his admission. Echocardiography revealed a non-homogenous mass, and the pathology examination of the pericardial biopsy was compatible with angiosarcoma.

J Teh Univ Heart Ctr 1 (2009) 49-50

Keywords: Heart neoplasms • Angiosarcoma • Neoplasms • Heart

# Introduction

**P**rimary tumors of the heart are extremely rare, with a prevalence rate of around 0.01% in collective autopsy studies.<sup>1</sup> Angiosarcomas with the inclusion of Kaposi sarcomas account for 30% of primary cardiac sarcomas.<sup>2</sup> In this article, we describe a case of a malignant angiosarcoma.

# Case Report

A 22-year-old man presented with dyspnea functional class II-III. Aside from a history of progressive exertional dyspnea commencing one month previously, the patient had no other symptoms. Because of massive pleural effusion, a chest tube had been inserted and pleural and pericardial biopsy obtained. The pericardial biopsy showed fibrinoid pericarditis, and the cytology of his pleural effusion revealed no malignant cells. He was subsequently referred to our center for further evaluations. On presentation, the patient's vital signs were stable, but there was a decreased lung sound especially in the left lung and the laboratory

studies were all normal. Transthoracic and transesophageal echocardiographic examinations were conducted, which demonstrated a large left atrium mass (5×6 cm) with the involvement of the interatrial septum, roof, and the lateral side of the right atrium with extra cardiac extension and pleuropericardial effusion (Figures 1, 2, and 3). A thoracic surgeon was consulted, and biopsy was taken via thoracoscopy so as to define the nature of the mass, which was determined to be malignant secondary to the pleuropericardial effusion and the extension of the mass. Thoracoscopy revealed multiple small nodules on the pericardium, and biopsy was taken. The result of the pathological examination was compatible with angiosarcoma, which was confirmed by immunohistochemistry staining. Chemotherapy was commenced at the discretion of our hematologist, but an acute sudden dyspnea in the first session of chemotherapy led to the patient's death.

# Discussion

Primary tumors of the heart are extremely rare, with a prevalence rate of around 0.01% in collective autopsy

\*Corresponding Author: Maryam Moshkani Farahani, Assistant Professor of Cardiology, Baqiatallah Medical and Research Center, Baqiatollah Hospial, Sheikh Bahai Street, Molasadra Street, Tehran, Iran. 1435913343. Tel: +98 21 88211864. Fax: +98 21 88211864. Email: moshkani\_farahani@ yahoo.com.

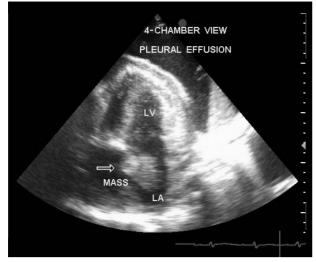

Figure 1. Left atrial mass (arrow) with pericardial effusion (4-chamber view) LV, Left ventricle; LA, Left atrium

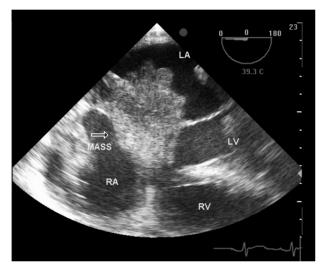

Figure 2. Transesophageal echocardiographic view of the mass (arrow) with involvement of interatrial septum

RA, Right atrium; LV, Left ventricle; RV, Right ventricle; LA, Left atrium

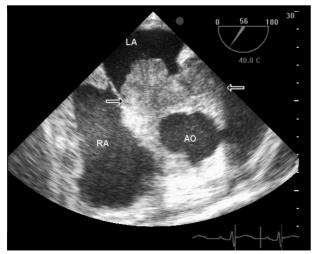

Figure 3. Transesophageal echocardiographic view of the mass (arrows) AO, Aorta; RA, Right atrium; LA, Left atrium

studies. The majority of primary cardiac tumors are benign. Myxomas are the most common primary cardiac tumors, while angiosarcomas are the commonest primary malignant tumors.1 Angiosarcomas with the inclusion of Kaposi sarcomas account for 30% of primary cardiac sarcomas.<sup>2</sup> There is a 3:1 male-to-female ratio amongst patients with angiosarcomas.3 Patients usually present with right-sided heart failure or tamponade as well as systemic signs such as fever and weight loss 3 This case of angiosarcoma of the heart is presented herein because of the extreme rarity of its location. Not only did our patient have extensive cardiac involvement but his other organs were involved as well and the tumor was not primarily from the right side of the heart. Unfortunately, the progression of the disease after diagnosis was extremely rapid and the patient died following the first course of chemotherapy.

# References

1. Amonkar GP, Deshpande JR. Cardiac angiosarcoma. Cardiovasc Pathol 2006;15:57-58.

2. Burke AP, Cowan D, Virmani R. Primary sarcomas of the heart. Cancer 1992;69:387-395.

3. Sabatin MS, Colucci WS, Schoen FJ. Primary tumors of the heart. In: Zipes DP, Libby P, Bonow RO, Braunwald E, eds. Braunwald's heart disease. 7th ed. Philadelphia: W. B. Sunders; 2005. p. 1741-1755.